HEALTHY SKIN STRUCTURES

HEALTHY SKIN SECTION

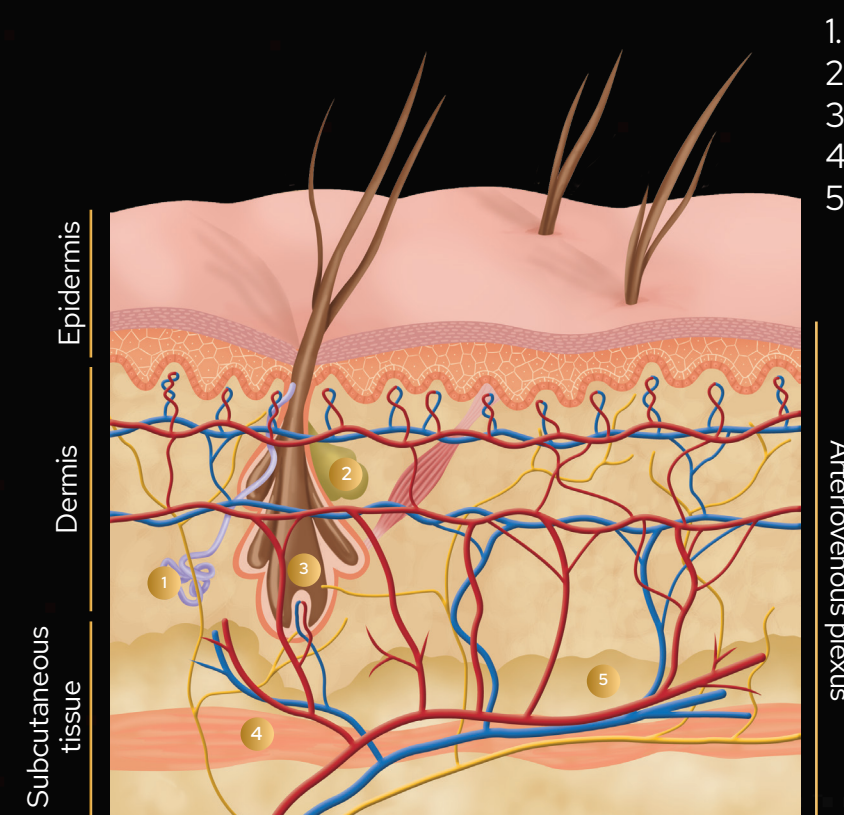

1. Apocrine gland
2. Sebaceous gland
3. Hair follicle
4. Cutaneous muscle
5. Adipose tissue

STRUCTURE OF HAIR FOLLICLE



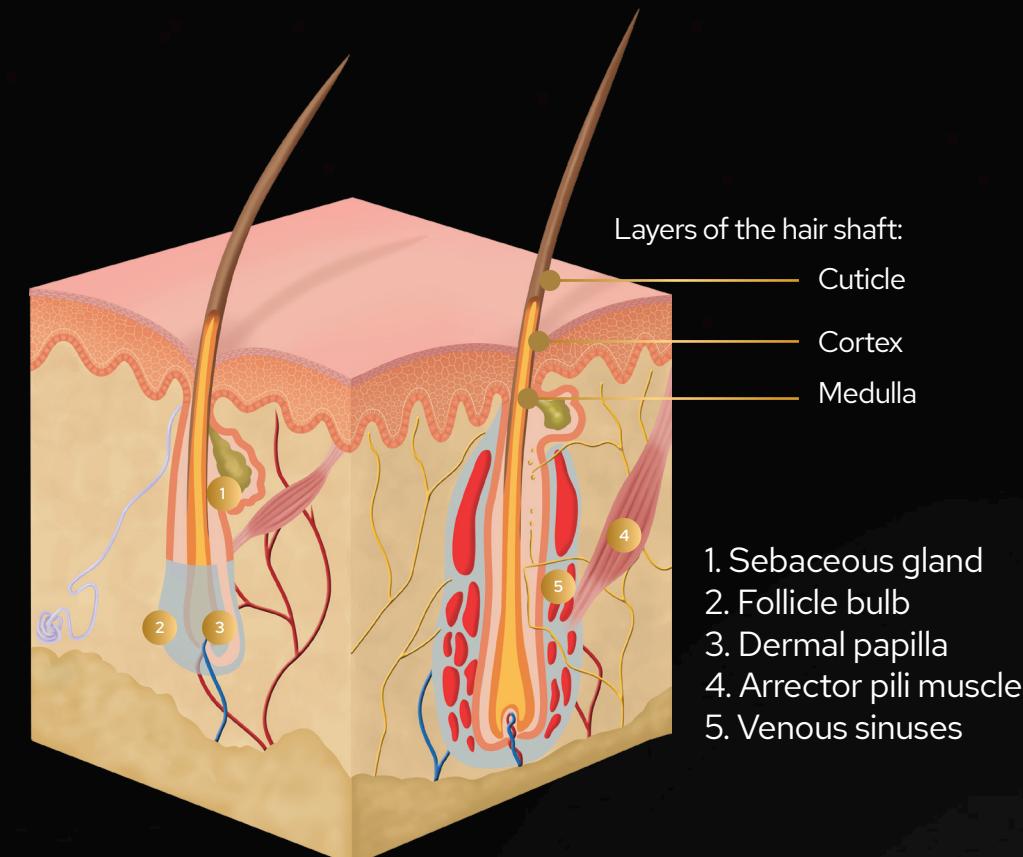

STRUCTURE OF FOOTPAD



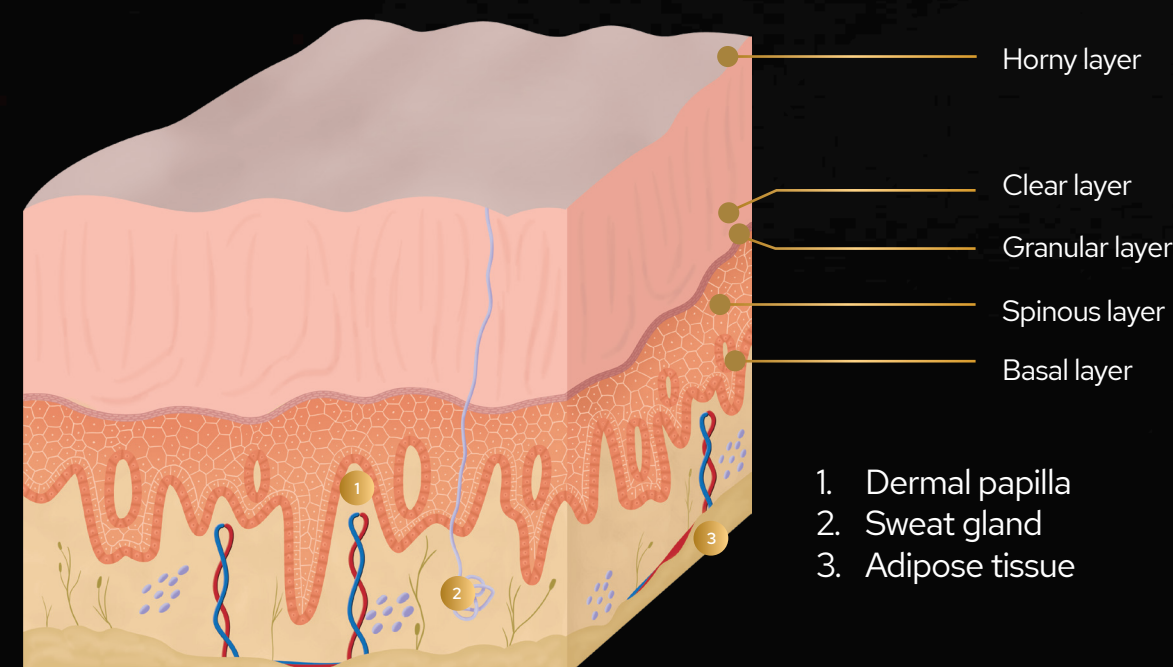

ANATOMY OF THE CLAW AND TRIMMING TECHNIQUE



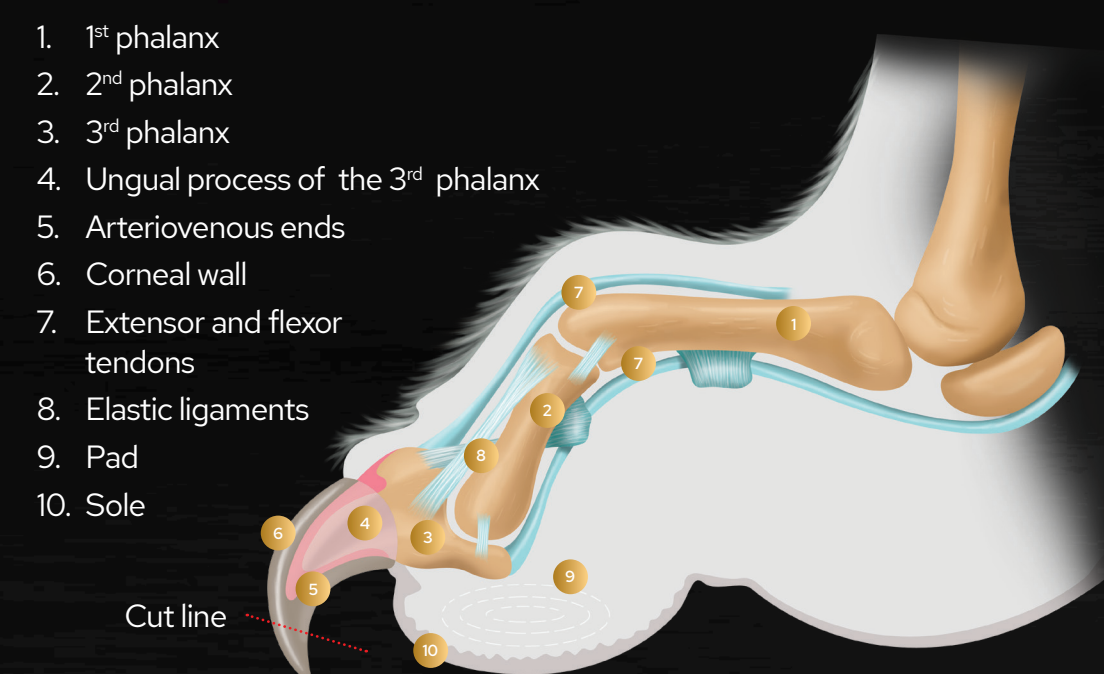

CLINICAL SIGNS OF SKIN CONDITIONS

OTITIS: INNER EAR CANAL INFLAMMATION

1. Apocrine gland
2. Sebaceous gland
3. Hair follicle
4. Cutaneous muscle
5. Adipose tissue



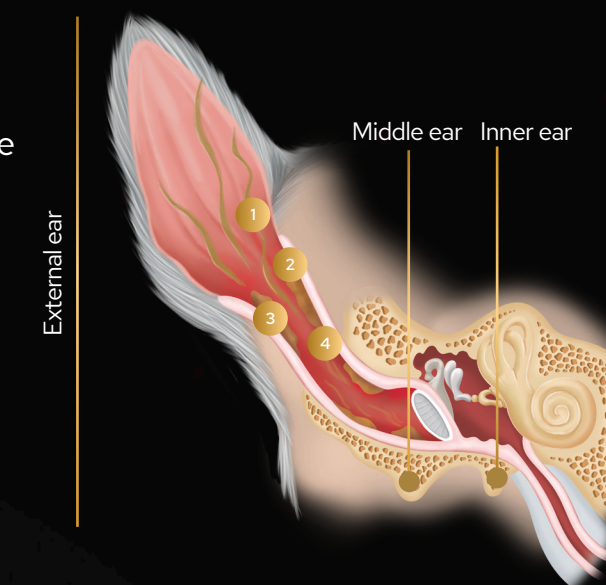

1. Excessive head shaking and scratching
2. Bad odour
3. Inflammation (thickening of ear canal)
4. Excess of exudate (secretions)
5. Erythema (redness)

ACTINIC KERATOSIS

1. Erythema (redness)
2. Flaking of skin
3. Crusts
4. Alopecia ((hair loss)



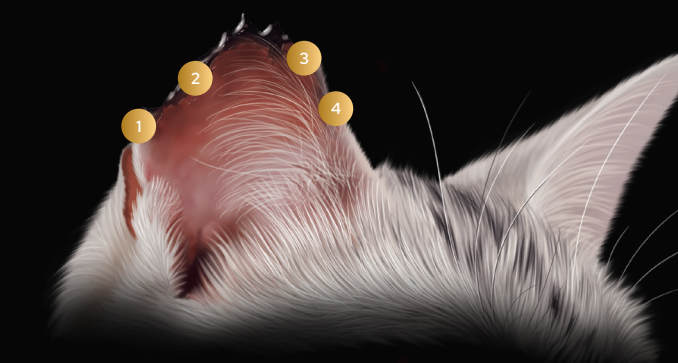

CONJUNCTIVITIS

1. Spasmodic blinking
2. Inflammation (swelling)
3. Erythema (redness)
4. Visible 3rd eyelid
5. Discharge



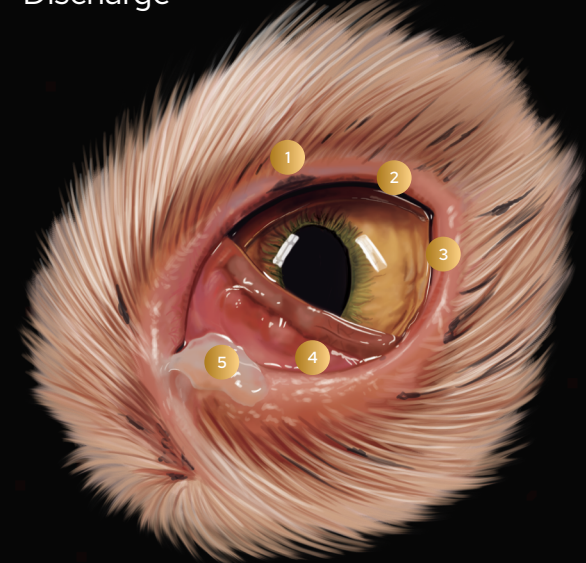

STAGES OF PRURITUS (ITCHING)

